

【原著論文】

- Daa T, Kashima K, Kaku N, Suzuki M, Yokoyama S
Mutations in components of the Wnt signaling pathway in adenoid cystic carcinoma
Mod Pathol (2004) 17(12), 1475-82. [PubMed ID: 15195113](#)
- Kaku N, Kashima K, Daa T, Nakayama I, Yokoyama S
Herpes simplex infection in urothelial carcinoma
Virchows Arch (2004) 445(1), 68-73. [PubMed ID: 15156316](#)
- Nakatani Y, Miyagi Y, Takemura T, Oka T, Yokoi T, Takagi M, Yokoyama S, Kashima K, Hara K, Yamada T, Nozawa A, Inayama Y, Sakamoto K, Ogawa N, Kitamura H, Resl M, Cho SH, Koss MN, Mark EJ
Aberrant nuclear/cytoplasmic localization and gene mutation of beta-catenin in classic pulmonary blastoma: beta-catenin immunostaining is useful for distinguishing between classic pulmonary blastoma and a blastomatoid variant of carcinosarcoma
Am J Surg Pathol (2004) 28(7), 921-7. [PubMed ID: 15223963](#)
- Yada K, Kashima K, Daa T, Kitano S, Fujiwara S, Yokoyama S
Expression of CD10 in basal cell carcinoma
Am J Dermatopathol (2004) 26(6), 463-71. [PubMed ID: 15618927](#)



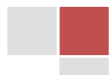

- Nakatani Y, Masudo K, Nozawa A, Inayama Y, Yamanaka S, Ito T, Kitamura H, Notohara K, Kashima K, Yokoyama S, Tsujimoto M, Tamai S, Abe Y, Resl M, Mark EJ
Biotin-rich, optically clear nuclei express estrogen receptor-beta: tumors with morules may develop under the influence of estrogen and aberrant beta-catenin expression
Hum Pathol (2004) 35(7), 869-74. [PubMed ID: 15257551](#)
- Okamoto S, Hisaoka M, Daa T, Hatakeyama K, Iwamasa T, Hashimoto H
Primary pulmonary synovial sarcoma: a clinicopathologic, immunohistochemical, and molecular study of 11 cases
Hum Pathol (2004) 35(7), 850-6. [PubMed ID: 15257548](#)
- Kimura Y, Noguchi T, Kawahara K, Kashima K, Daa T, Yokoyama S
Genetic alterations in 102 primary gastric cancers by comparative genomic hybridization: gain of 20q and loss of 18q are associated with tumor progression
Hum Pathol (2004) 17(11), 1328-37. [PubMed ID: 15154013](#)
- 矢野信次, 加島健司, 駄阿 勉, 仲松知子, 卜部省悟, 辻 浩一, 中山 巖, 横山繁生
エポキシ樹脂超薄切片を用いた各種ペプチドホルモンに対する免疫電顕
医学生物学電子顕微鏡技術学会誌 (2004) 18, 21-4.
[J-GLOBAL ID: 200902234496322137](#)



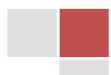

- 矢野信次, 加島健司, 駄阿 勉, 卜部省悟, 辻 浩一, 中山 巖, 横山繁生
エポキシ樹脂包埋材料の免疫電顕を可能にする抗原賦活・抗体反応法 : 分泌カ粒とペ
プチドホルモンの同定
病理と臨床 (2004) 22(5), 528-34. [J-GLOBAL ID: 200902215348455123](#)

【症例報告】

- Payano M, Kondo Y, Kashima K, Daa T, Yatsuka T, Kida H, Nakayama I,
Yokoyama S
Two cases of nondura-based clear cell meningioma of the cauda equina
APMIS (2004) 112(2), 141-7. [PubMed ID: 15056231](#)
- Ueo T, Kashima K, Daa T, Kashima N, Tsuji K, Hisaoka M, Yokoyama S
A case of tenosynovial chondromatosis with tophus-like deposits
APMIS (2004) 112(9), 624-8. [PubMed ID: 15601313](#)
- Nasu K, Ueda T, Kai S, Anai H, Kimura Y, Yokoyama S, Miyakawa I
Gastrointestinal stromal tumor arising in the rectovaginal septum
Int J Gynecol Cancer (2004) 14(2), 373-7. [PubMed ID: 15086741](#)
- Matsumoto S, Mori H, Takaki H, Ishitobi F, Shuto R, Yokoyama S
Malignant lymphoma with tumor thrombus in the portal venous system
Abdom Imaging (2004) 29(4), 460-2. [PubMed ID: 15024520](#)



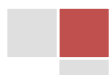

- Sasaki A, Ishio T, Bandoh T, Shibata K, Matsumoto T, Aramaki M, Kawano K, Kitano S, Kashima K, Yokoyama S
Clear cell carcinoma of the pancreas: an adenocarcinoma with unusual phenotype of duct cell origin
J Hepatobiliary Pancreat Surg (2004) 11(2), 140-4. [PubMed ID: 15127279](#)
- Sakaki M, Shek TW, Hirokawa M, Kashima K, Daa T, Gamachi A, Sano T
Melanotic oncocytic metaplasia of the nasopharynx: a report of seven cases and review of the literature
Virchows Arch (2004) 444(4), 345-9. [PubMed ID: 14762715](#)
- Mito K, Kashima K, Daa T, Miura T, Nakayama I, Yokoyama S
Localized peribronchial adenomyomatous hyperplasia arising from an ectatic bronchus with aspergilloma
APMIS (2004) 112(3), 218-21. [PubMed ID: 15153164](#)
- Takaoka H, Bain O, Uni S, Korenaga M, Kozek WJ, Shirasaka C, Aoki C, Otsuka Y, Fukuda M, Eshita Y, Daa T
Zoonotic onchocerciasis caused by a parasite from wild boar in Oita, Japan. A comprehensive analysis of morphological characteristics of the worms for its diagnosis
Parasite (2004) 11(3), 285-92. [PubMed ID: 15490753](#)



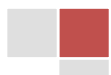

- Anan T, Imamura T, Yokoyama S, Fujiwara S
Erythema nodosum and granulomatous lesions preceding acute myelomonocytic leukemia
J Dermatol (2004) 31(9), 741-7. [PubMed ID: 15628321](#)
- Wang W, Fujiwara S, Seguchi S, Yokoyama S, Mizoguchi M
Acquired dermal melanocytosis: a case with conjunctival and gingival pigmentation
J Dermatol (2004) 31(9), 752-5. [PubMed ID: 15628323](#)
- Nagai T, Torishima R, Nakashima H, Tanahashi J, Iwata M, Ookawara H, Yokoyama S, Yada K, Sato R, Murakami K, Fujioka T
Duodenal gangliocytic paraganglioma treated with endoscopic hemostasis and resection
J Gastroenterol (2004) 39(3), 277-83. [PubMed ID: 15065006](#)
- Ogata M, Kikuchi H, Ono K, Ohtsuka E, Gamachi A, Kashima K, Nasu M
Spontaneous remission of Epstein-Barr virus-negative non-Hodgkin's lymphoma after withdrawal of cyclosporine in a patient with refractory anemia
Int J Hematol (2004) 79(2), 161-4. [PubMed ID: 15005345](#)
- 駄阿 勉, 加島健司, 永津 治, 橋本 洋, 横山繁生
大腿直筋内に発生した化骨性筋膜炎の1例
診断病理 (2004) 21(1), 94-6. [J-GLOBAL ID: 200902269223845054](#)



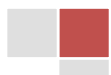

- 上尾哲也, 加島健司, 駄阿 勉, 清水史明, 藤原作平, 中山 巖, 横山繁生
静脈内化膿性肉芽腫(intravenous pyogenic granuloma)の1例
診断病理 (2004) 21(2), 159-62. [J-GLOBAL ID: 200902238557086003](#)
- 近藤能行, 加島健司, 駄阿 勉, 江藤崇彦, 中山 巖, 横山繁生
皮角形成を伴った線維形成性外毛根鞘腫 desmoplastic trichilemmoma の1例
診断病理 (2004) 21(2), 166-8. [J-GLOBAL ID: 200902247069553475](#)
- 蓓 亮, 正木久美, 麻生安曇, 加島健司, 駄阿 勉, 賀来直美, 藤原作平, 横山繁生
皮膚粘液癌の3例
診断病理 (2004) 21(2), 169-72. [J-GLOBAL ID: 200902256133282838](#)
- 上尾哲也, 加島健司, 駄阿 勉, 近藤能行, 中山 巖, 山根圭太郎, 横山繁生
所属リンパ節に病変が及んだ大腸メラノシスの1例
診断病理 (2004) 21(4), 317-20. [J-GLOBAL ID: 200902297951803914](#)
- ト部省悟, 辻 浩一, 駄阿 勉, 加島健司, 原岡正志, 津江裕昭, 結城康平, 林 麻耶,
横山繁生, 中山 巖
陰茎に発生した warty squamous cell carcinoma の1例
診断病理 (2004) 21(4), 345-8. [J-GLOBAL ID: 200902226262327370](#)
- 矢田一宏, 近藤能行, 加島健司, 駄阿 勉, 中山 巖, 高崎修旨, 宮野径章,
横山繁生
刺傷部に発生した原発性皮膚放線菌症の1例
診断病理 (2004) 21(4), 360-3. [J-GLOBAL ID: 200902276631364044](#)



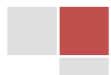

- 賀来直美, 加島健司, 駄阿 勉, 渡邊哲夫, 鈴木正志, 横山繁生

顎下腺 necrotizing sialometaplasia の 1 例

日本唾液腺学会誌 (2004) 45, 37-9. [J-GLOBAL ID: 200902226262327370](#)

- 近藤能行, 加島健司, 駄阿 勉, 倉富英治, 中山 巖, 横山繁生

封入体線維腫症（乳児指し線維腫症）の 1 例

診断病理 (2004) 21(4), 353-5. [J-GLOBAL ID: 200902235868765274](#)

- 木田佳子, 池邊太一, 加島健司, 駄阿 勉, 上尾哲也, 横山繁生

皮膚血管筋脂肪腫の 4 例

診断病理 (2004) 21(2), 173-6. [J-GLOBAL ID: 200902281085505247](#)

